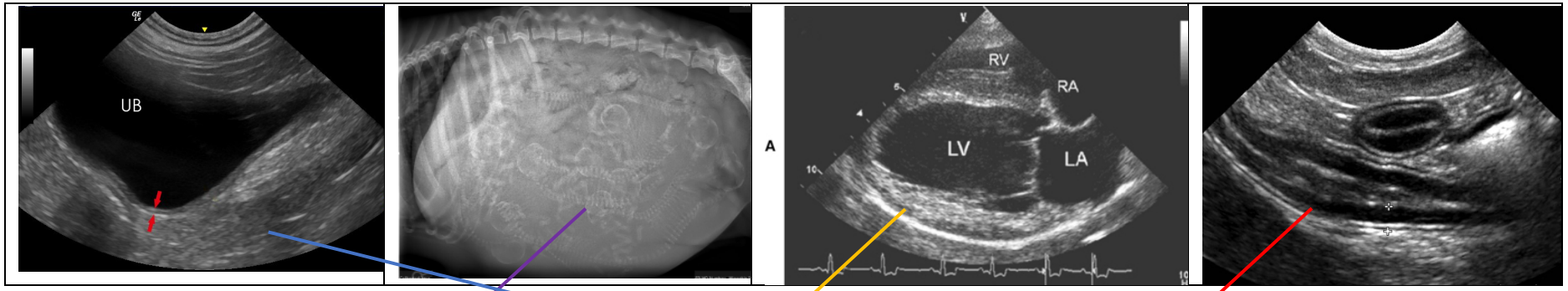
Optional Activity

Match the imaging picture to the correct description.



ABDOMINAL X-RAY OF PREGNANT DOG (WHITE SKELETONS OF THE PUPPIES ARE VISIBLE)	ULTRASOUND OF THE HEART (IT HAS 4 CHAMBERS FILLED WITH BLACK COLOURED FLUID)	ULTRASOUND OF INTESTINES (THESE CAN LOOK LIKE EITHER TUBES OR CIRCLES FILLED WITH BLACK FLUID, DEPENDING ON WHICH WAY THEY ARE VIEWED)	ULTRASOUND OF THE BLADDER (IF FULL, THE BLADDER CAN LOOK LIKE A BALLOON FILLED WITH BLACK FLUID)